- ✓ pleurite
- ✓ tergite
- ✓ sternite

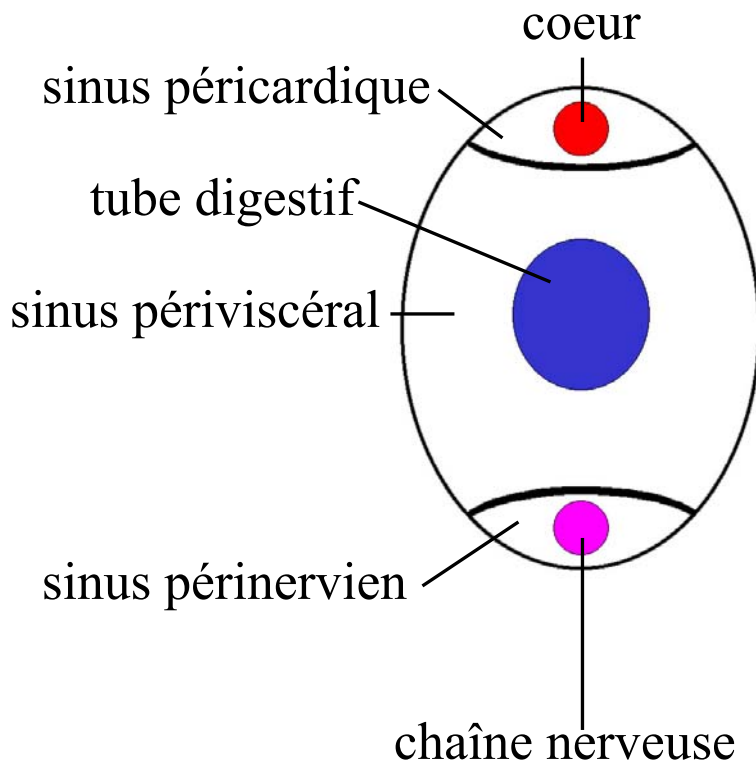

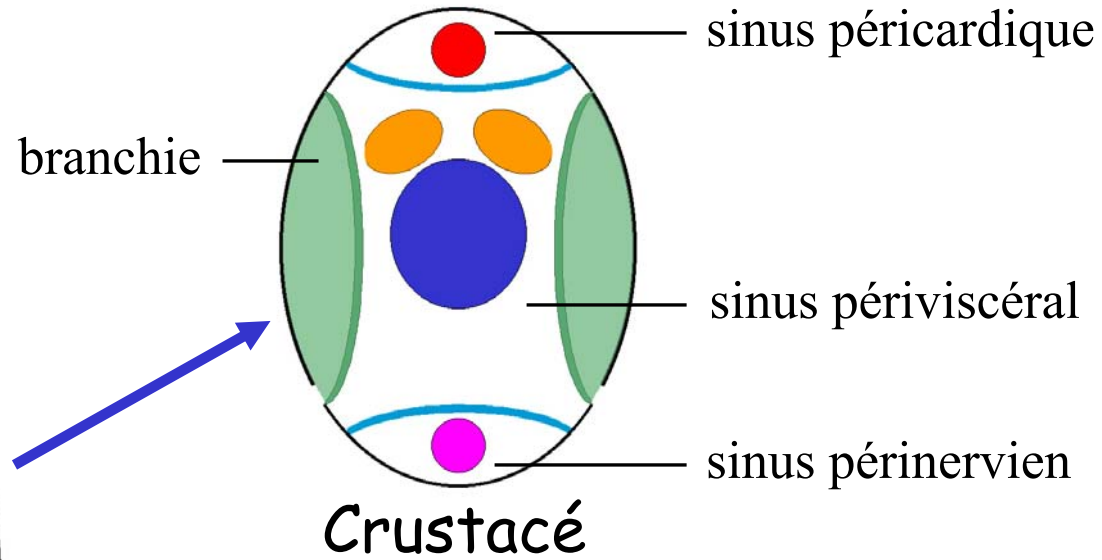

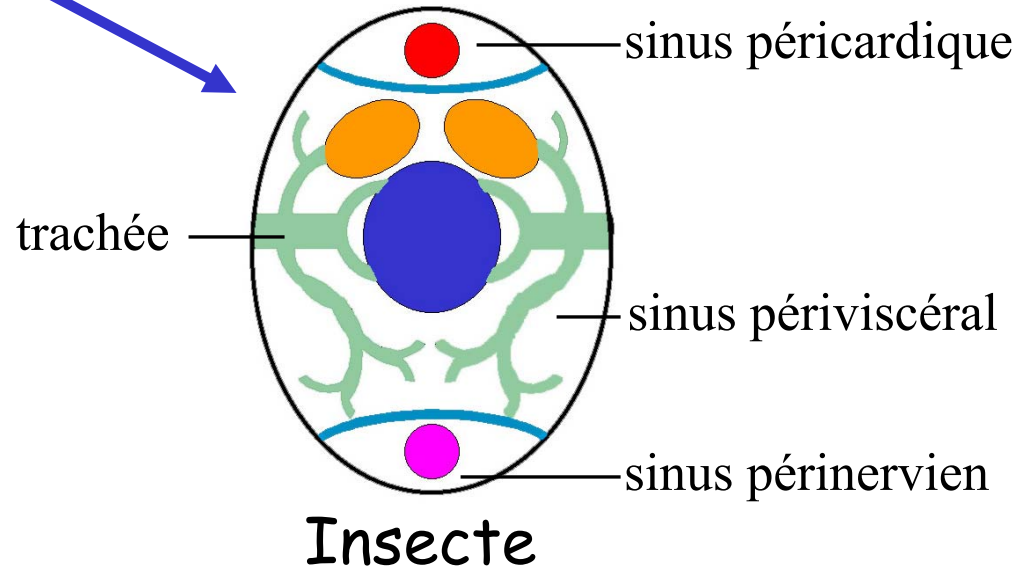

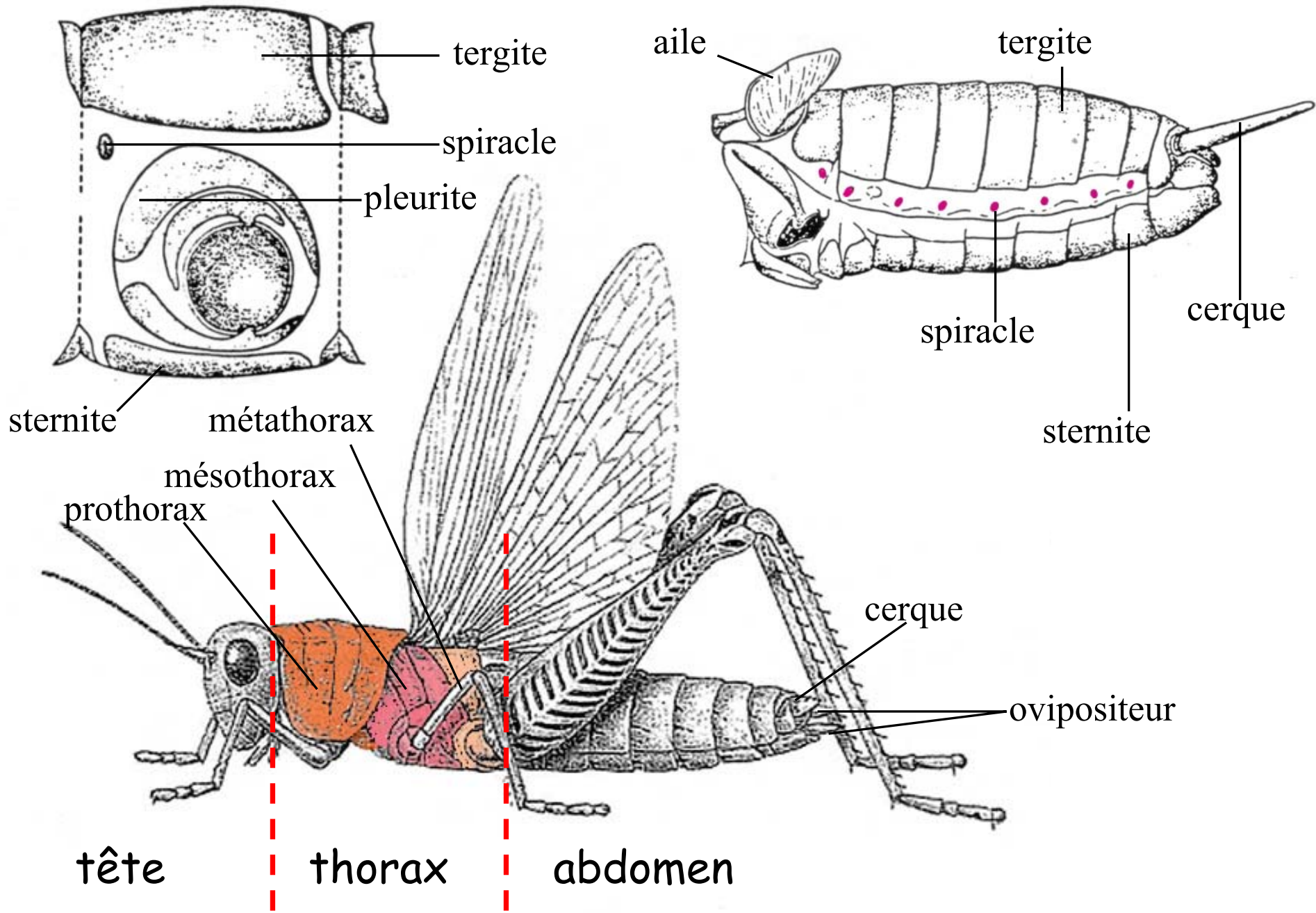

Vue latérale d'une sauterelle









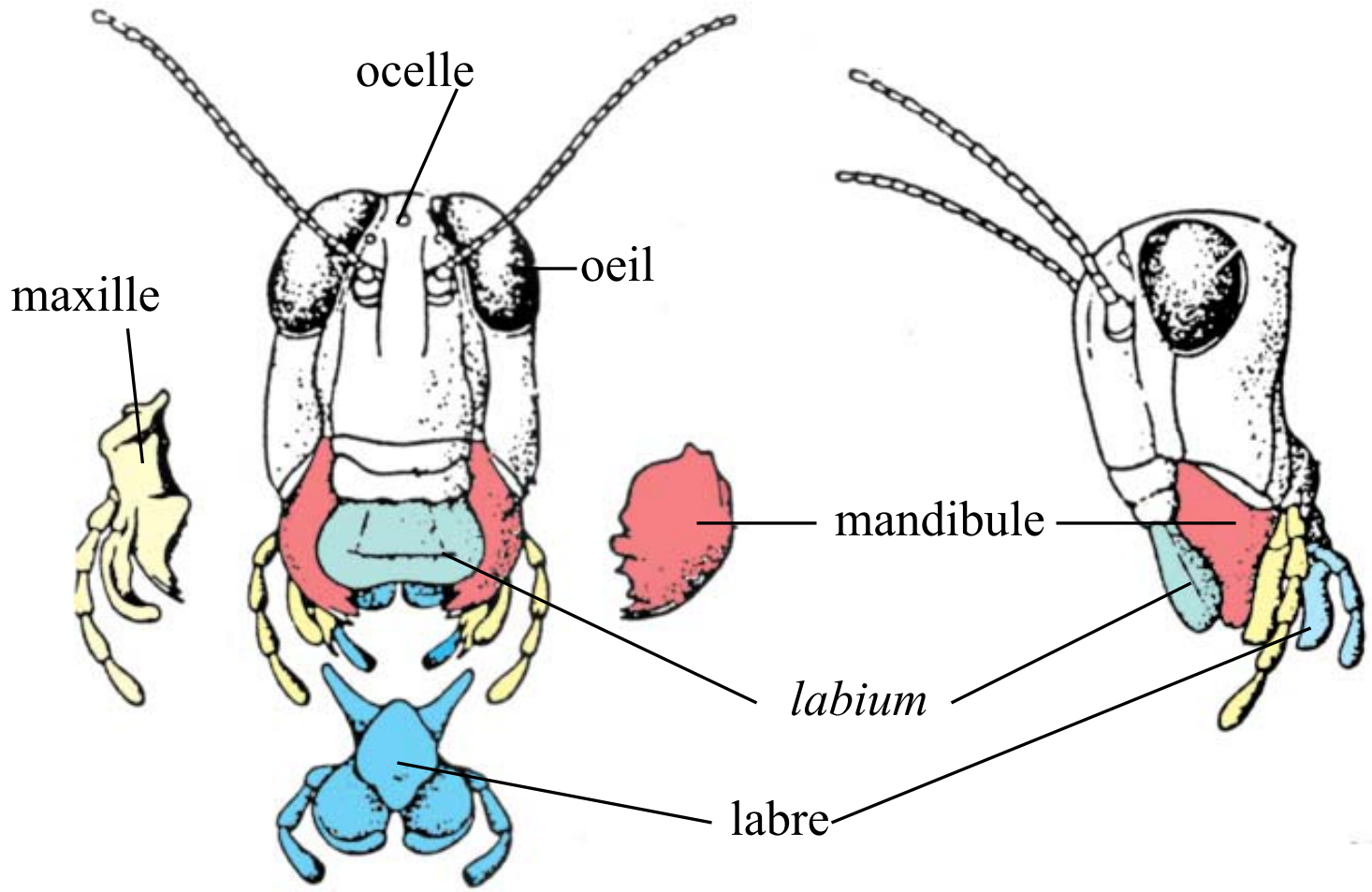

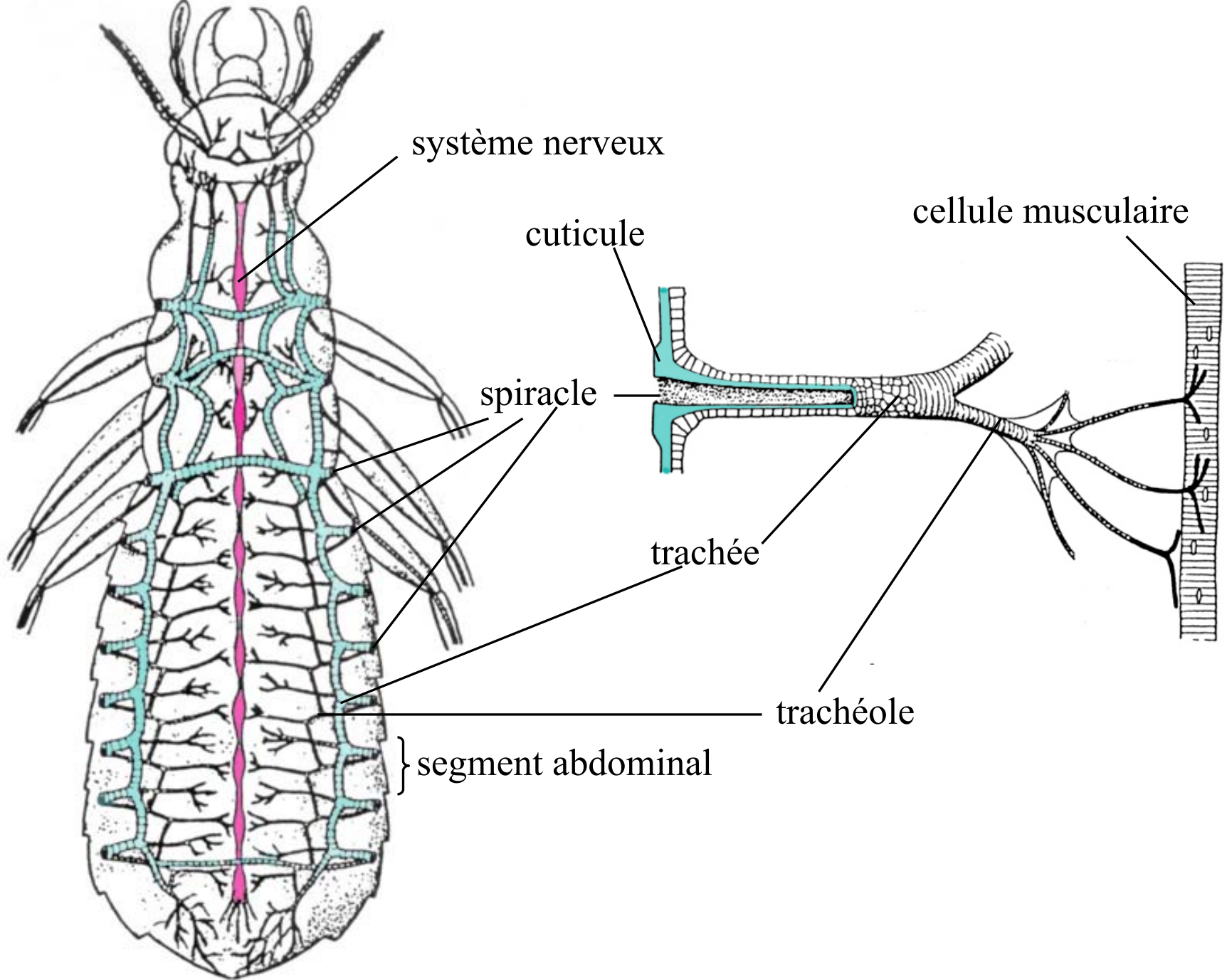

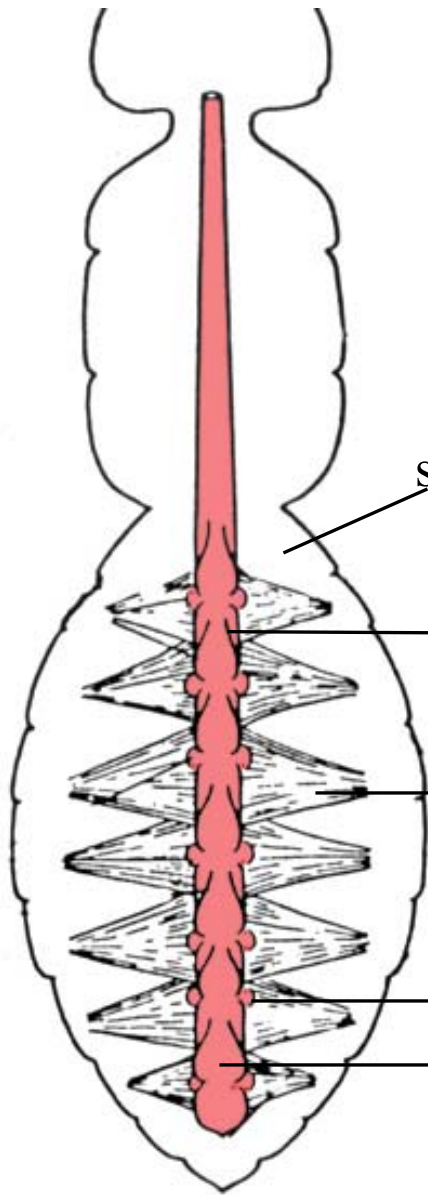

sinus péricardique

valvule

muscle aliforme

ostiole

ventricule



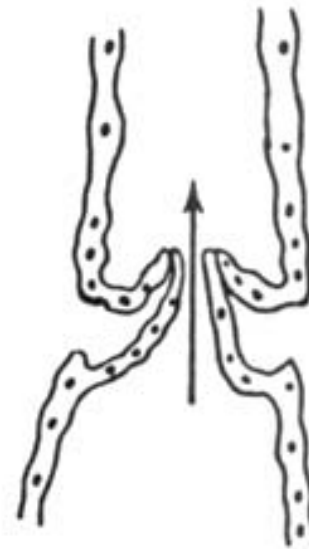

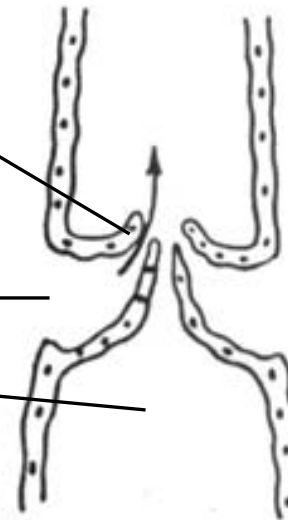

**stomodeum**

**mésentéron**

**proctodeum**

oesophage

proventricule

caecum gastrique

tubes de Malpighi

rectum

pharynx

jabot

anus







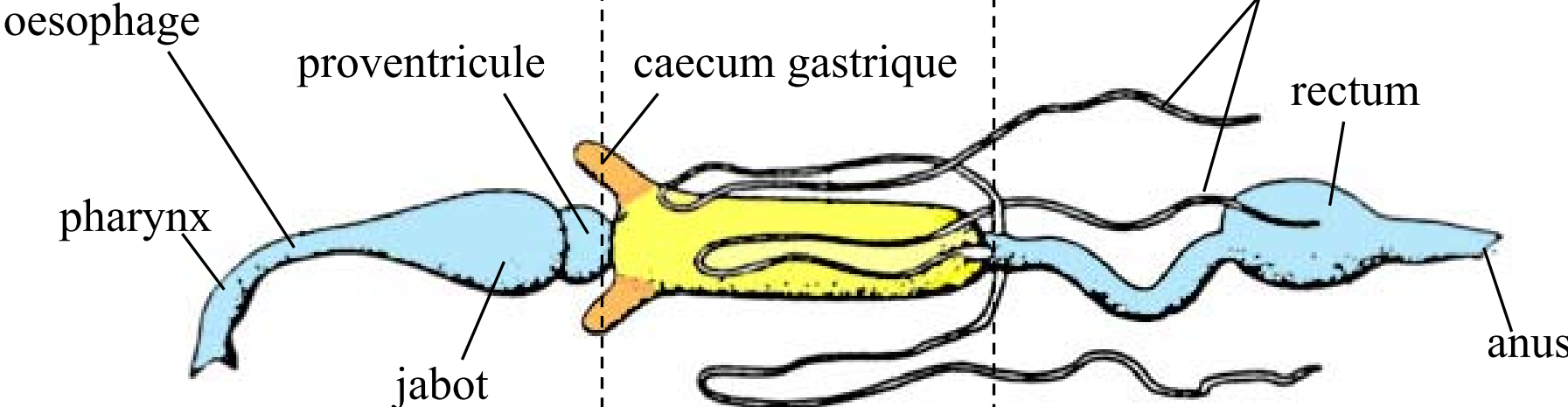

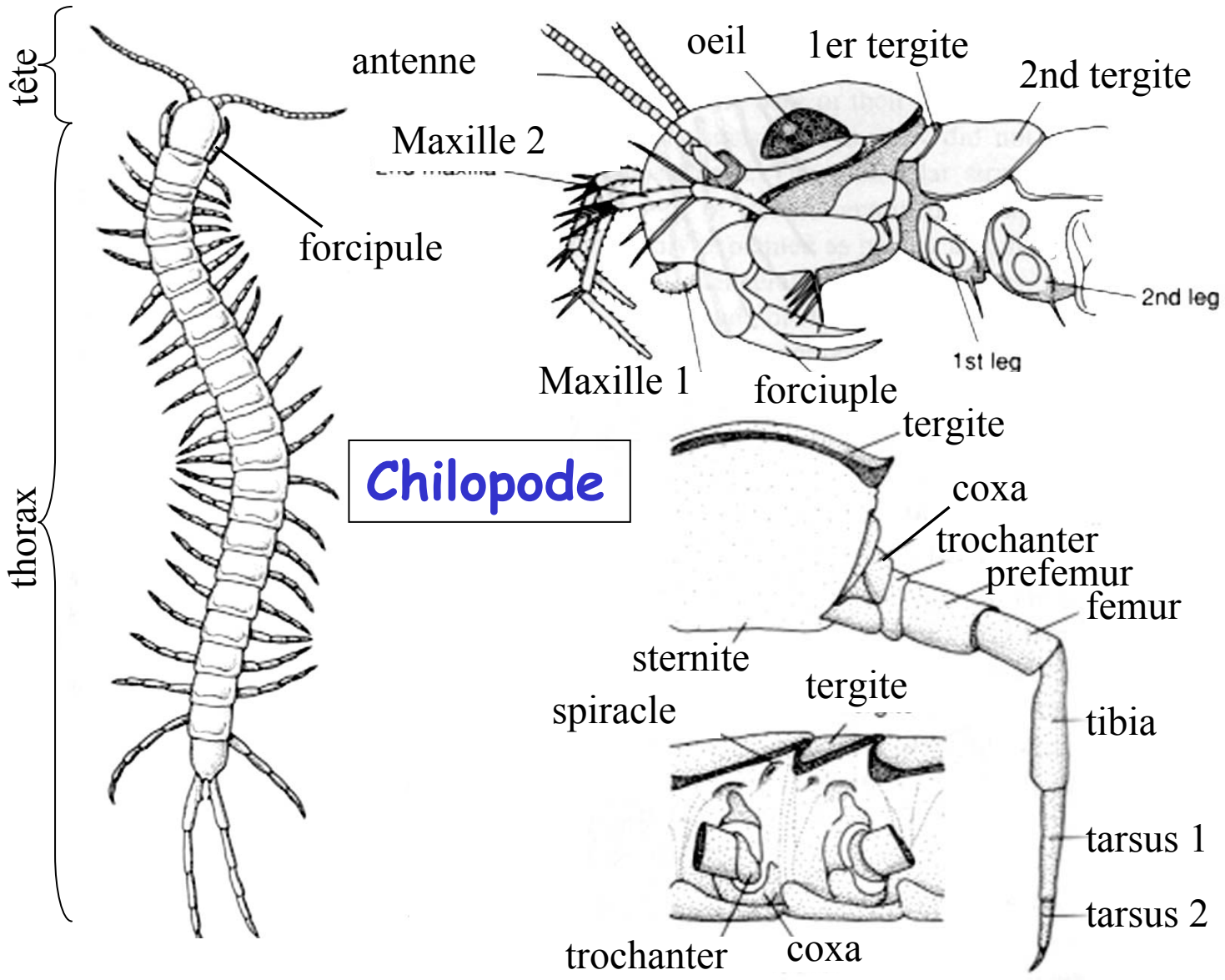

# Diplopede



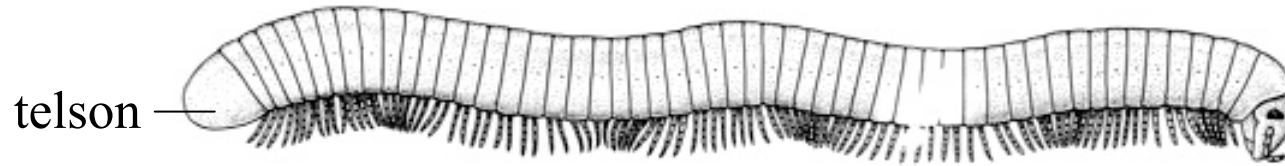

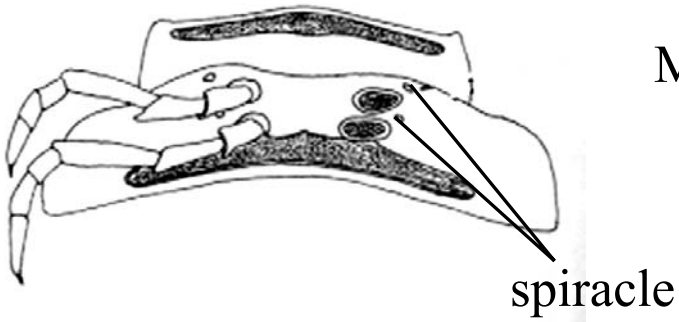

2nd segment

Mandibule

